Anatomy Model Labelling: The Heart

The Heart: Anterior

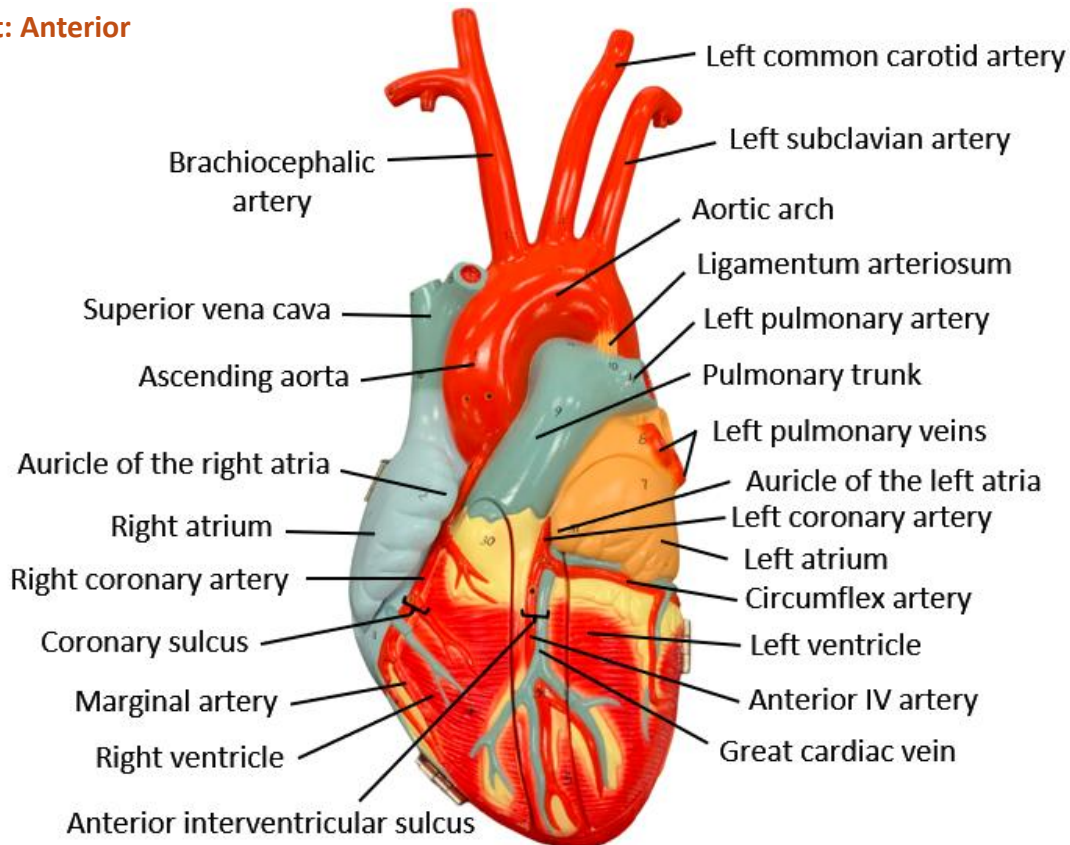

The Heart: Posterior



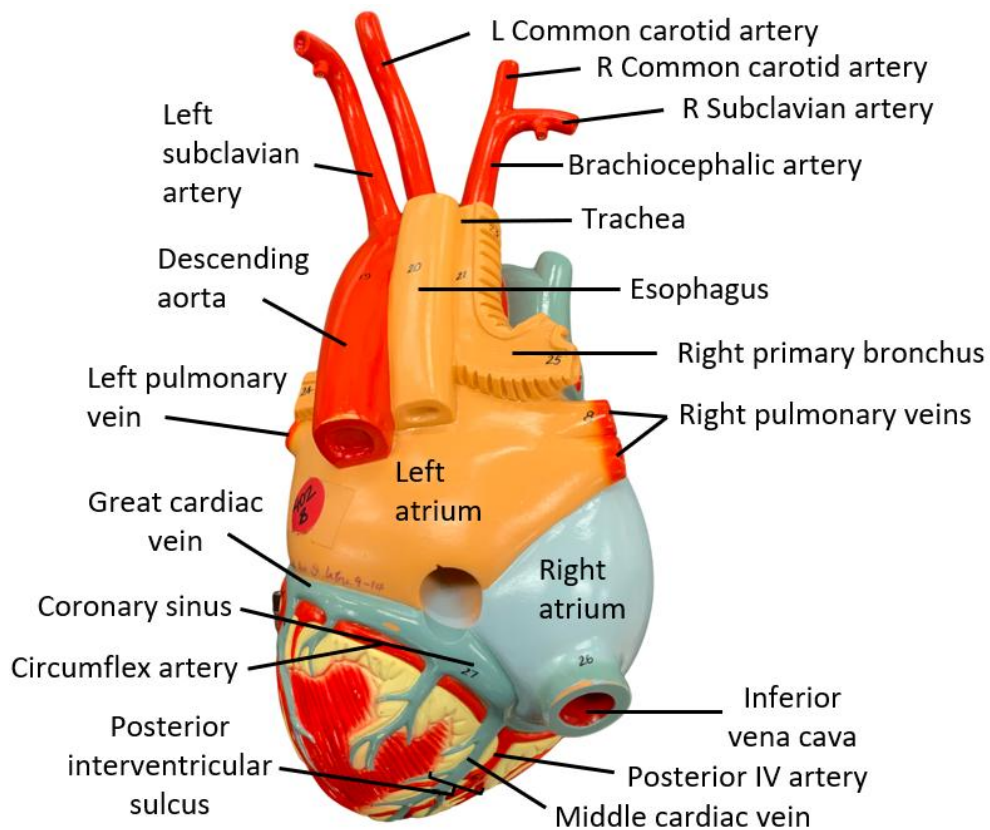

The Heart: Internal Structures





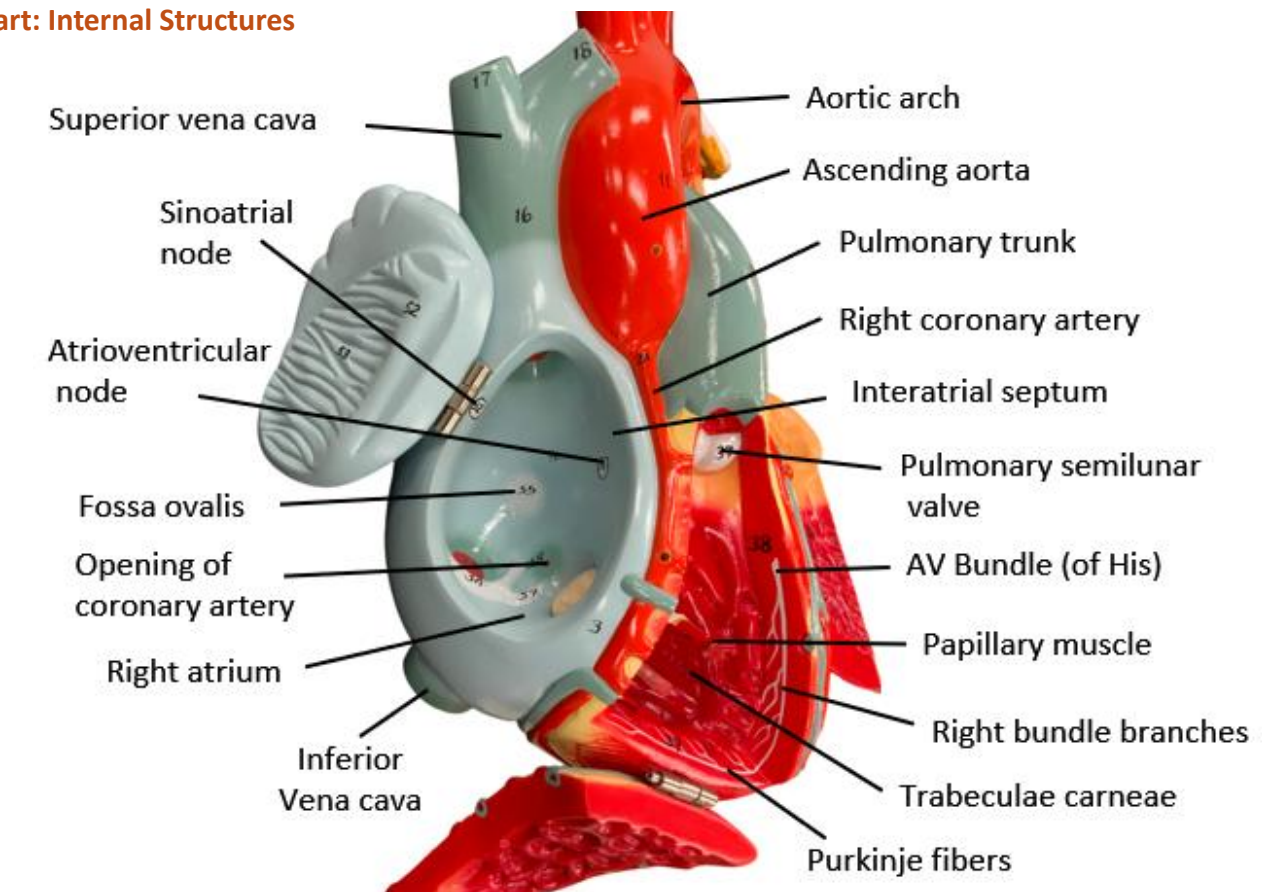

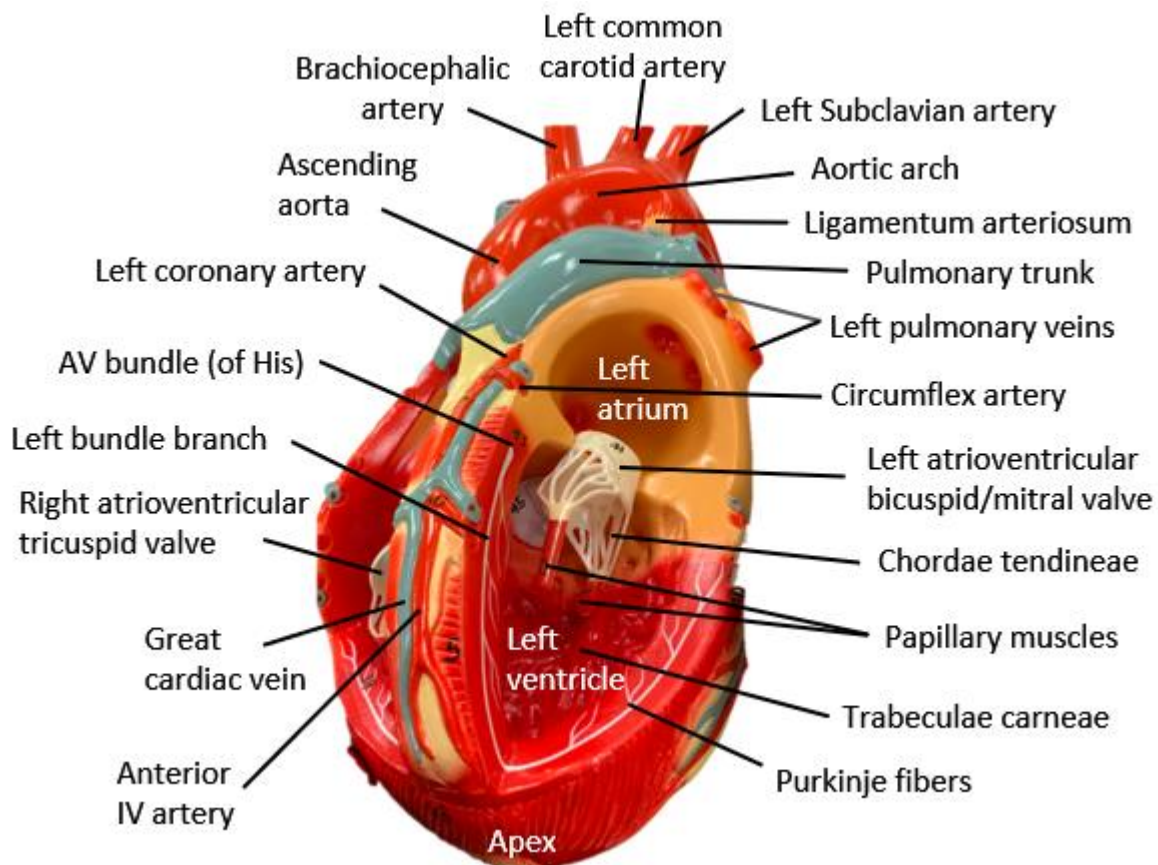

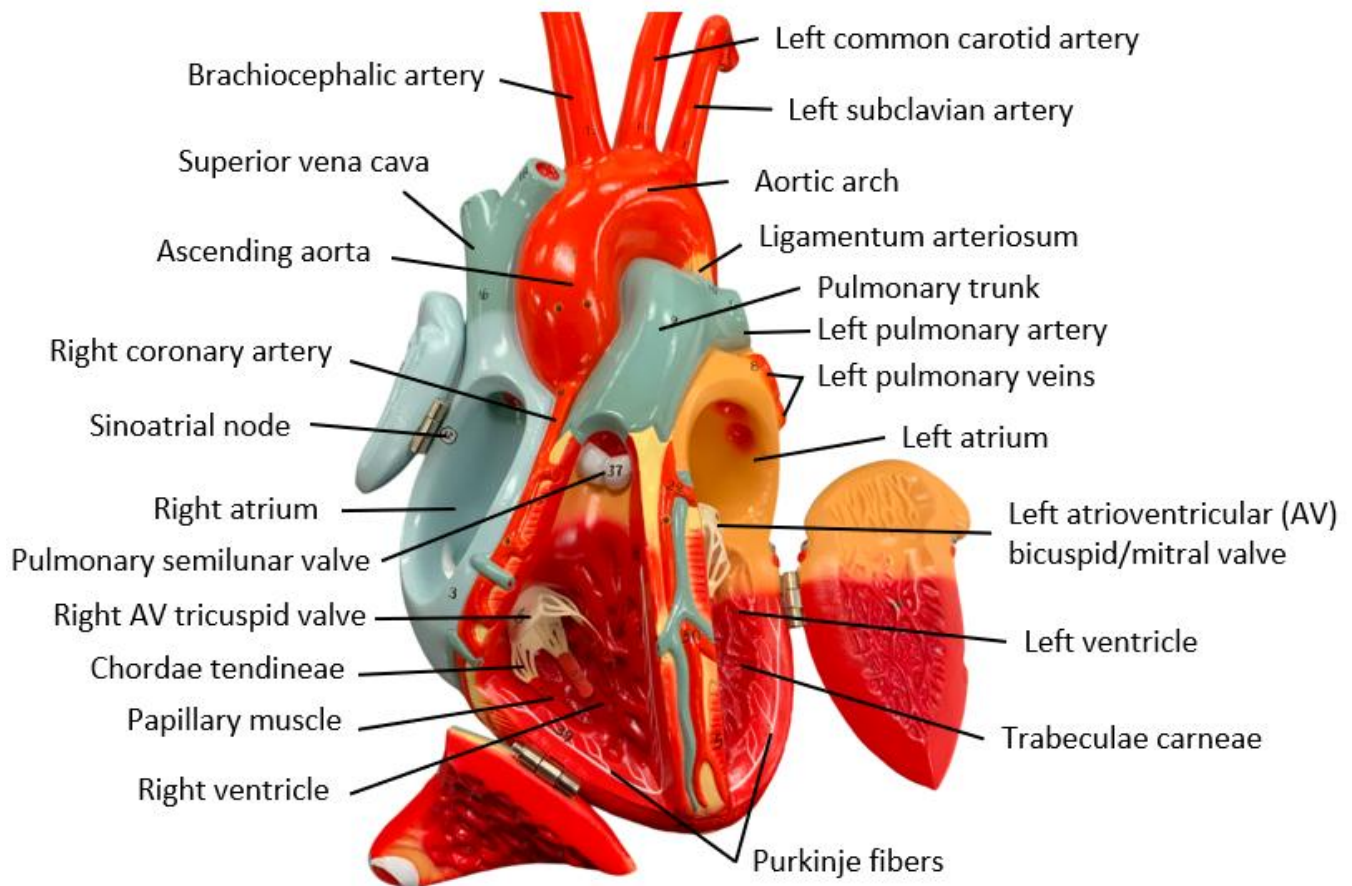

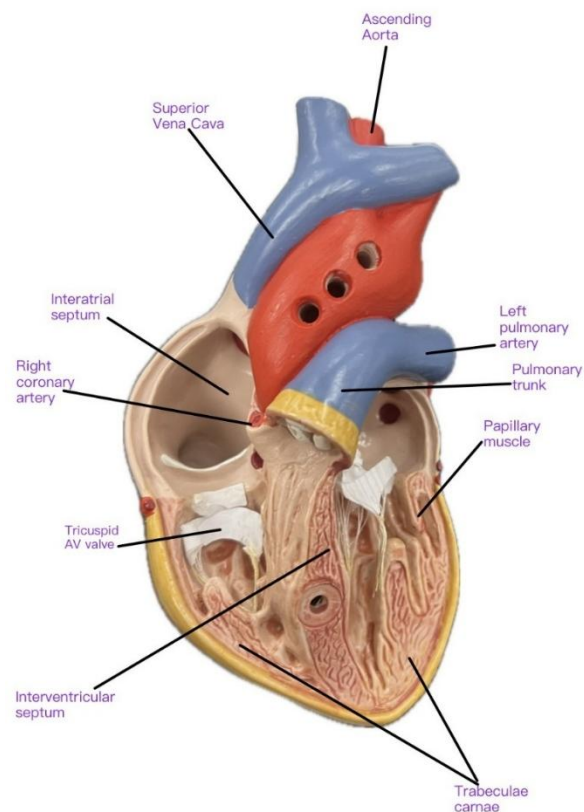

The 3 Tunics (Layers) of a Vein and an Artery

