# The Nervous System Anatomy Models

## 1. Anatomy of a Motor Neuron

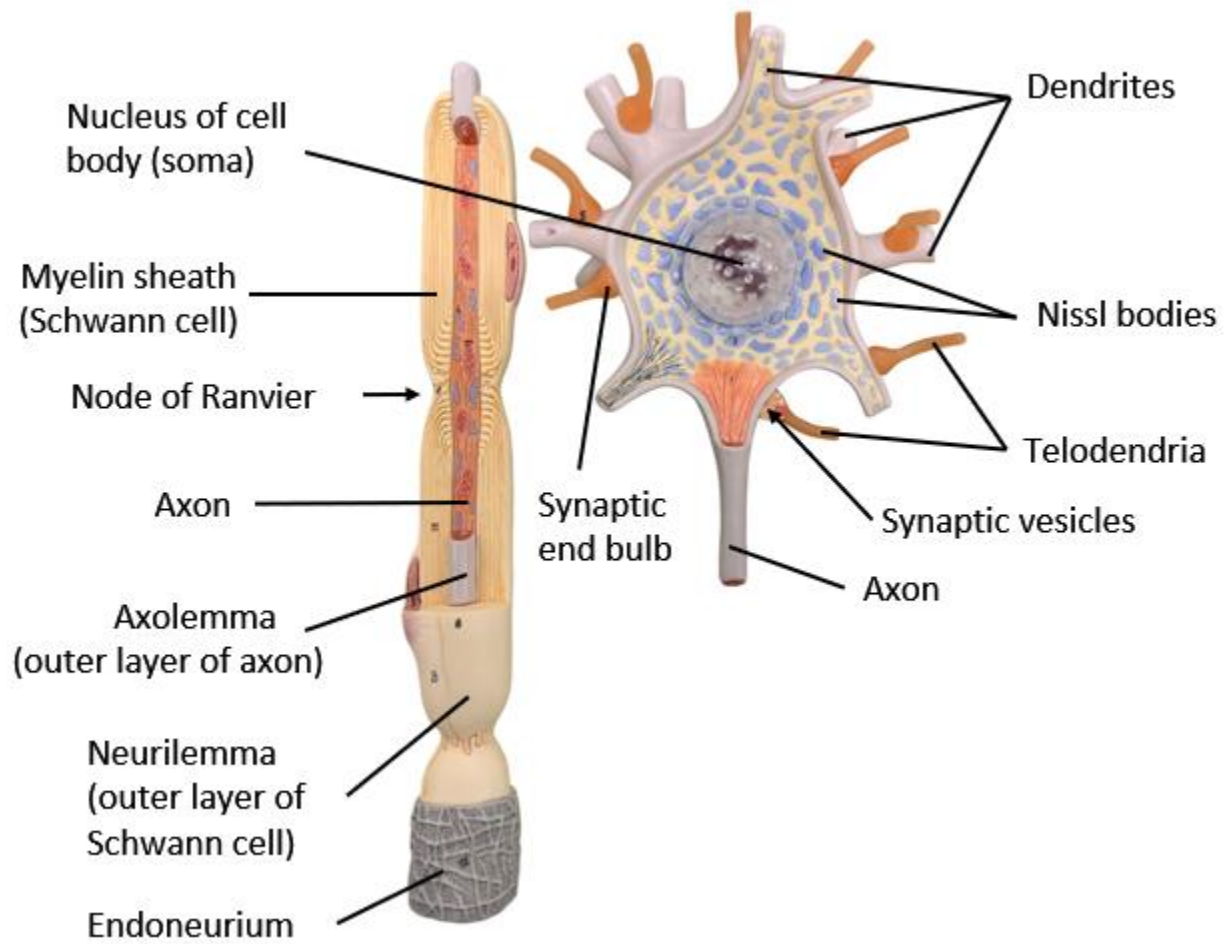

## Brain Model Anatomy – Labelled

### 2. Midsagittal section of Brain

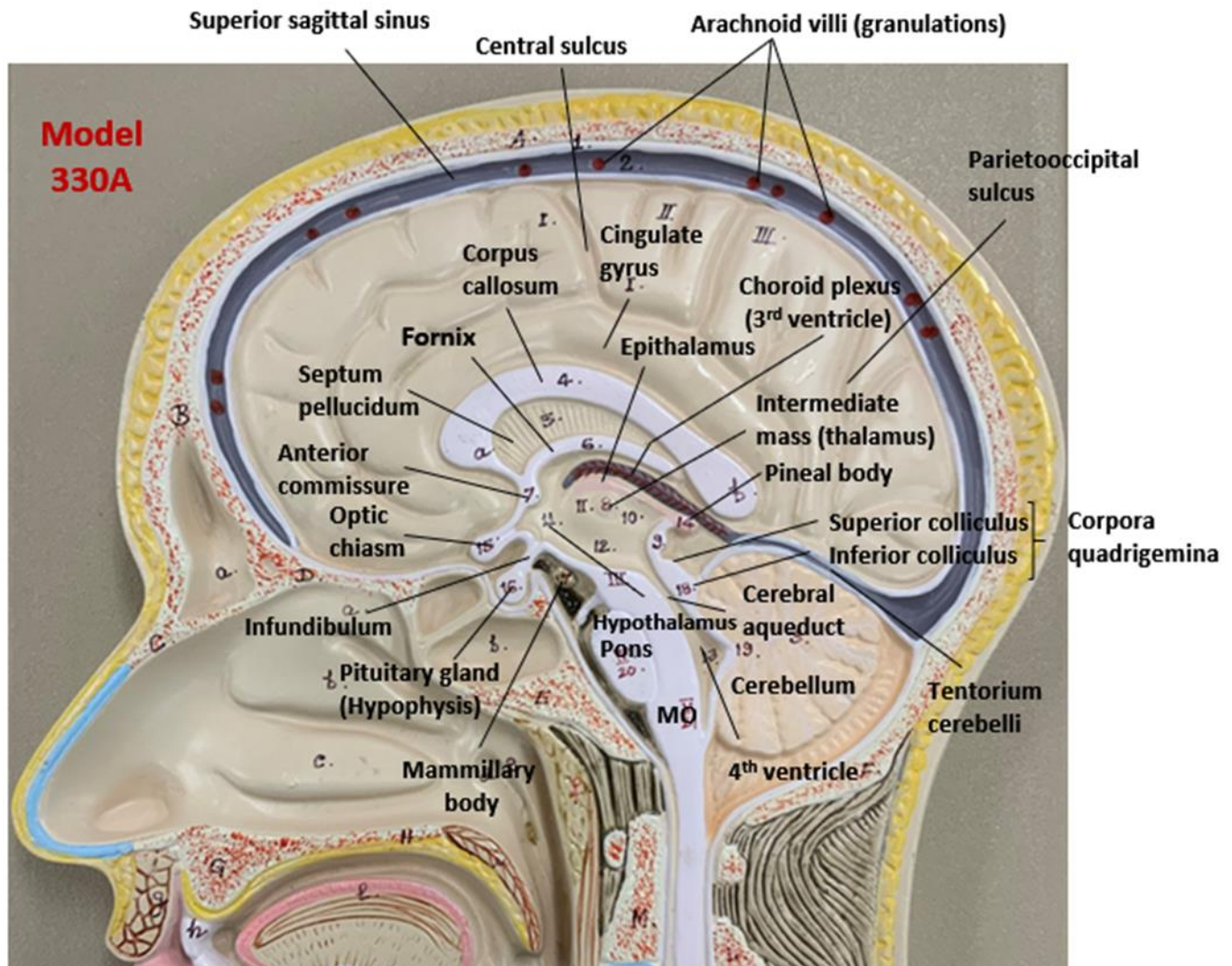

### 3. Cranial Meninges Midsagittal Section

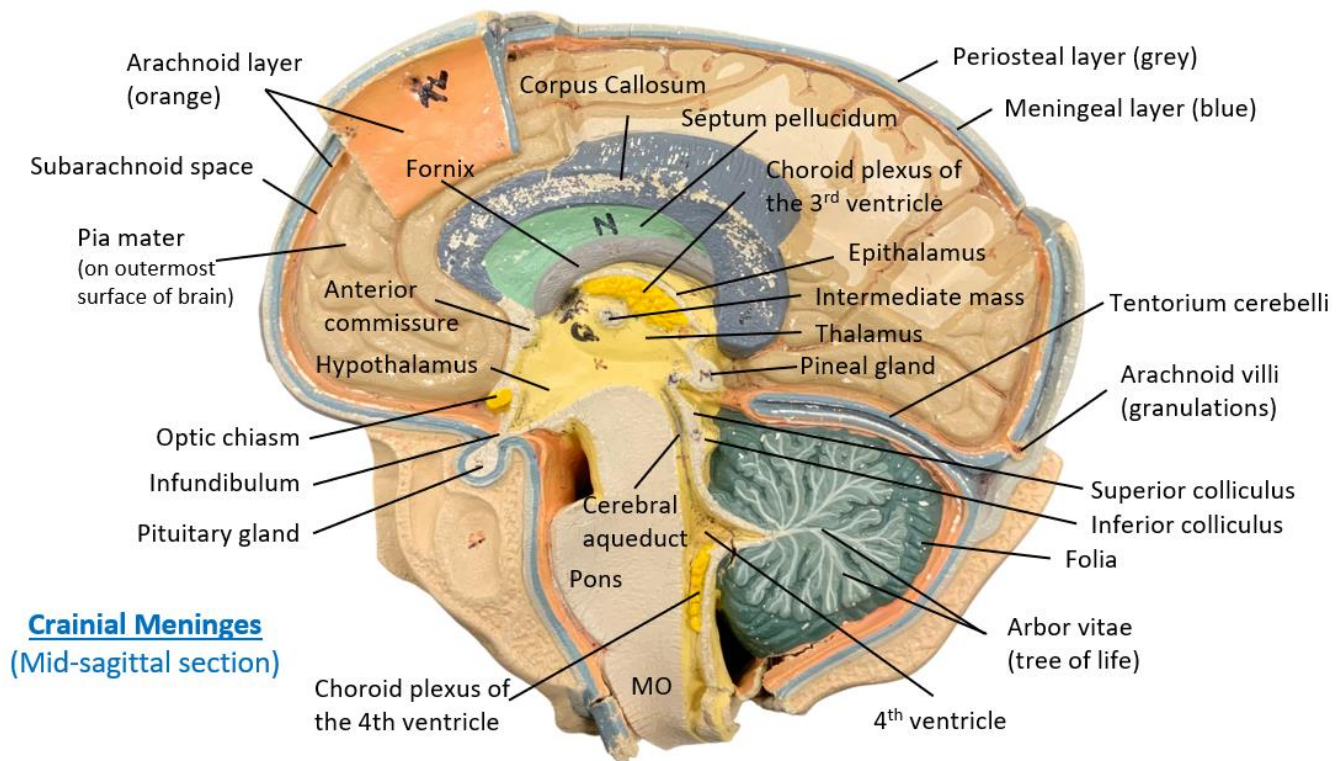

#### 4. Cranial Meninges Parasagittal Section



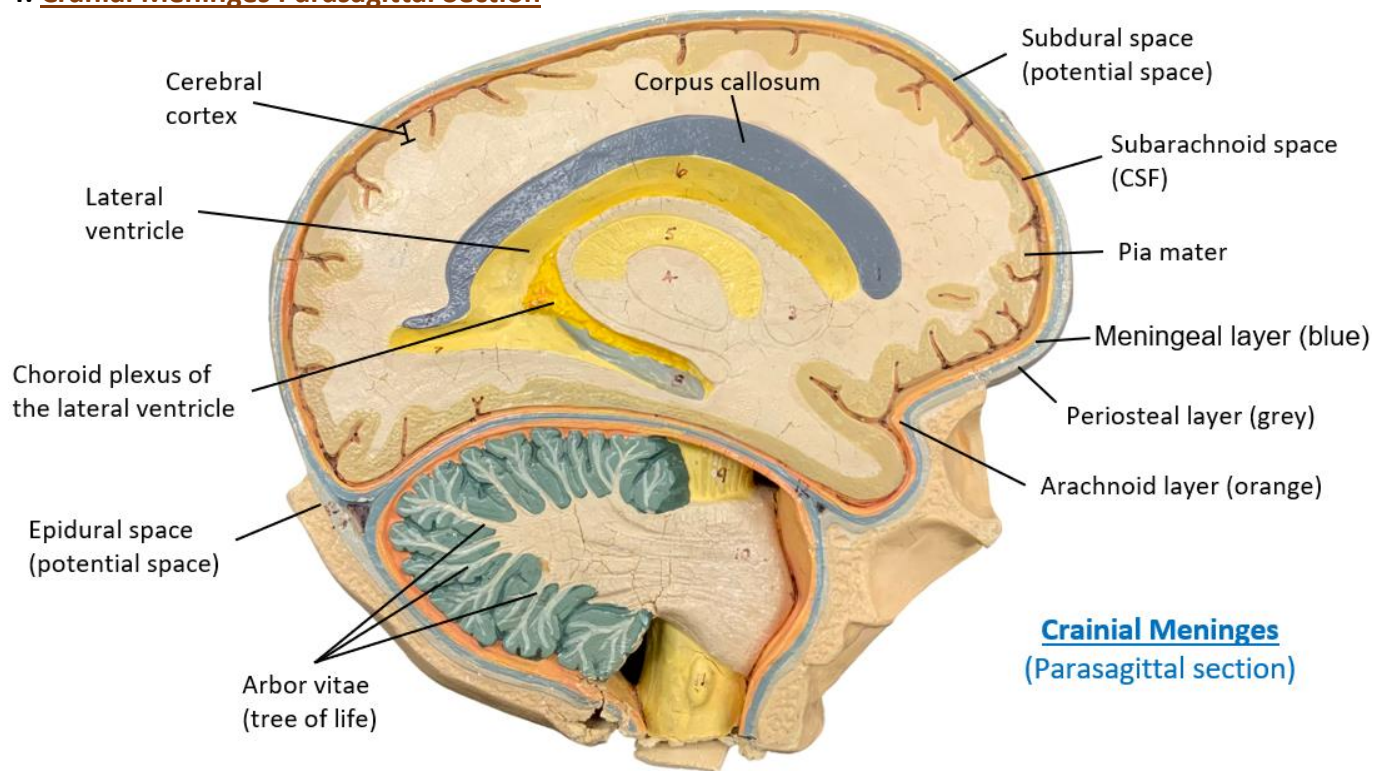

#### 5. Frontal view of the Ventricles of the Brain

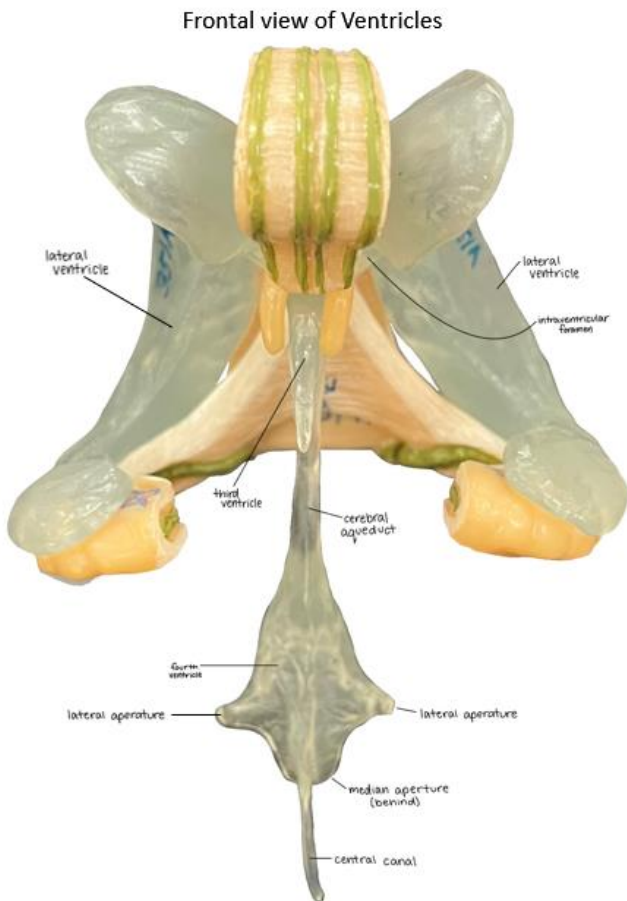

## 6. Midsagittal view of Brain



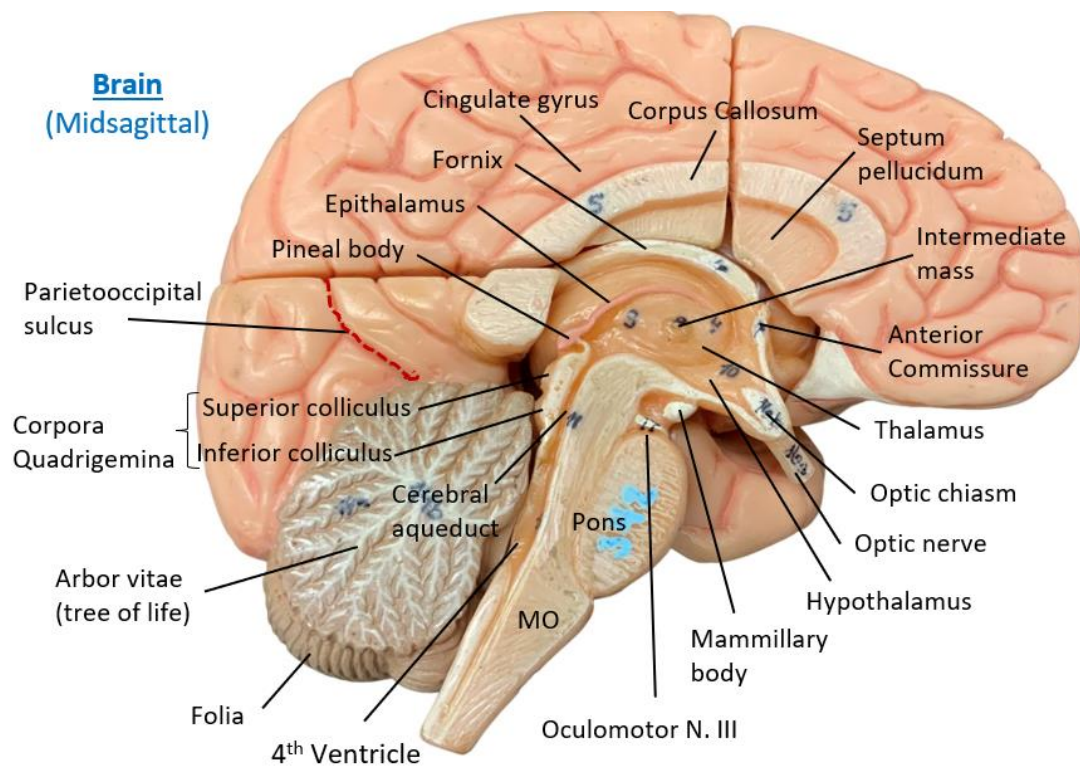

## Spinal Cord Model Anatomy – Labelled

### 7. Cross section (xs) of the Spinal Cord (with spinal meninges)



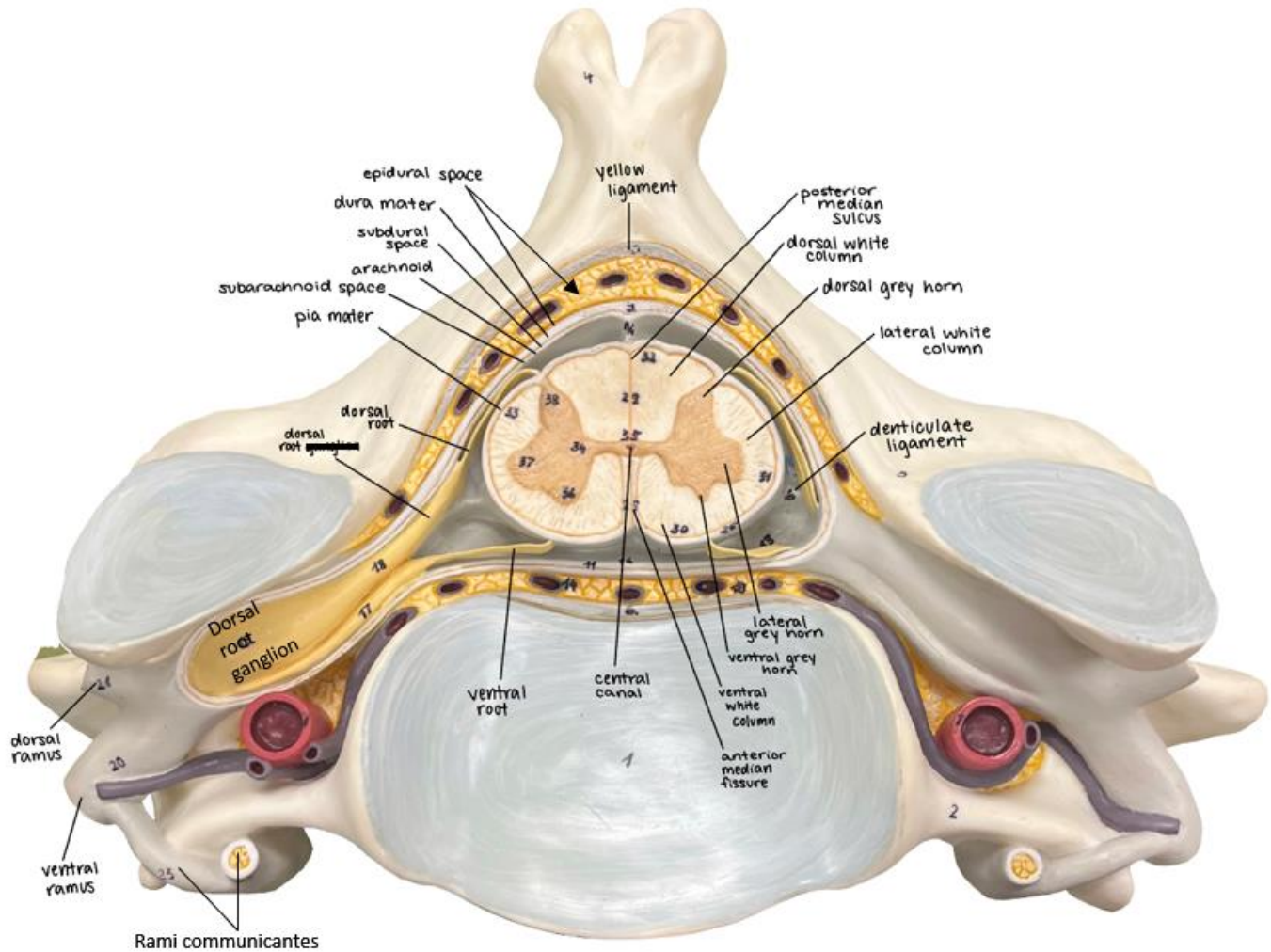

## Special Sense Model Anatomy – Labelled

### 8. The 3 Regions of the Ear



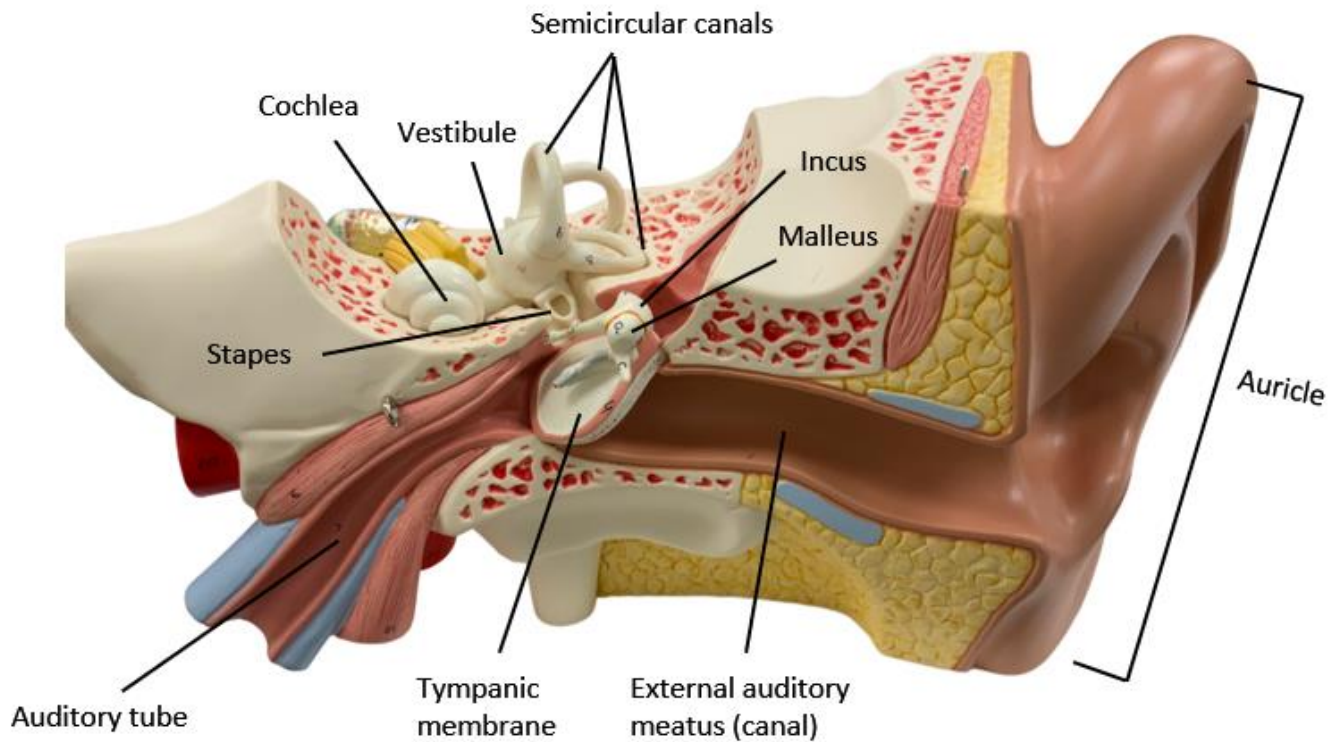

### 9. The Inner Ear

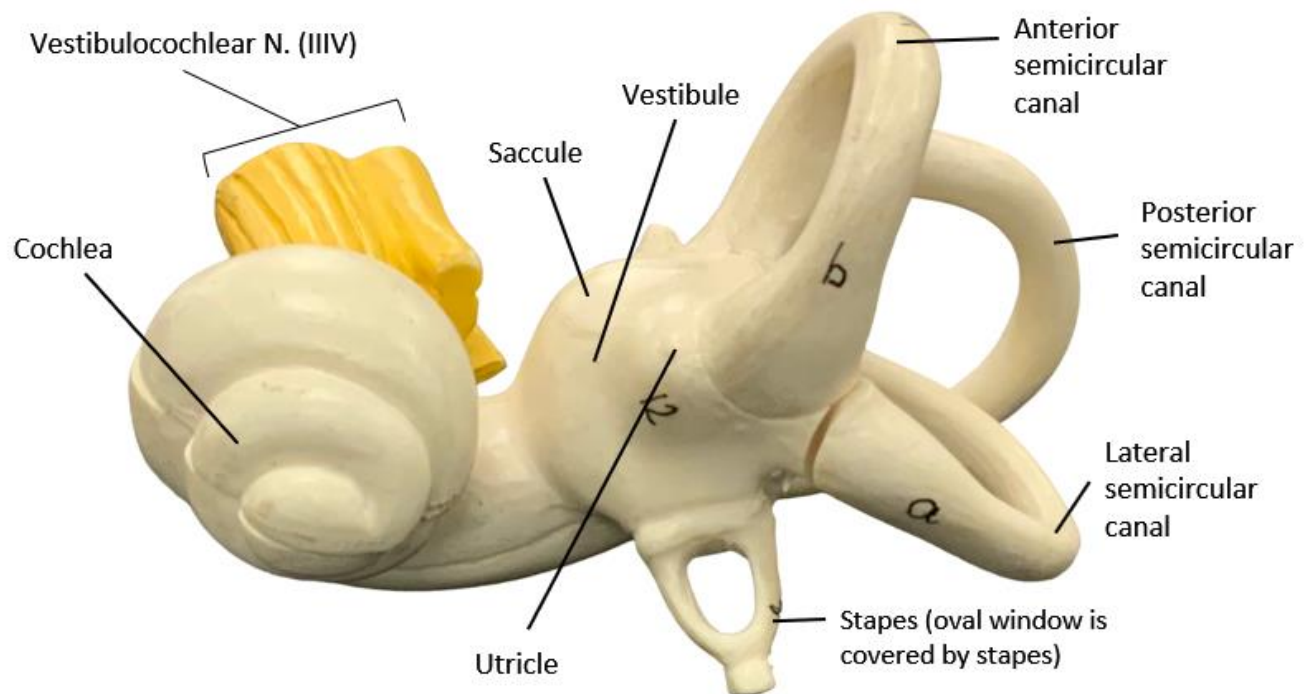

10. Cross section (xs) of Cochlea (inner ear)





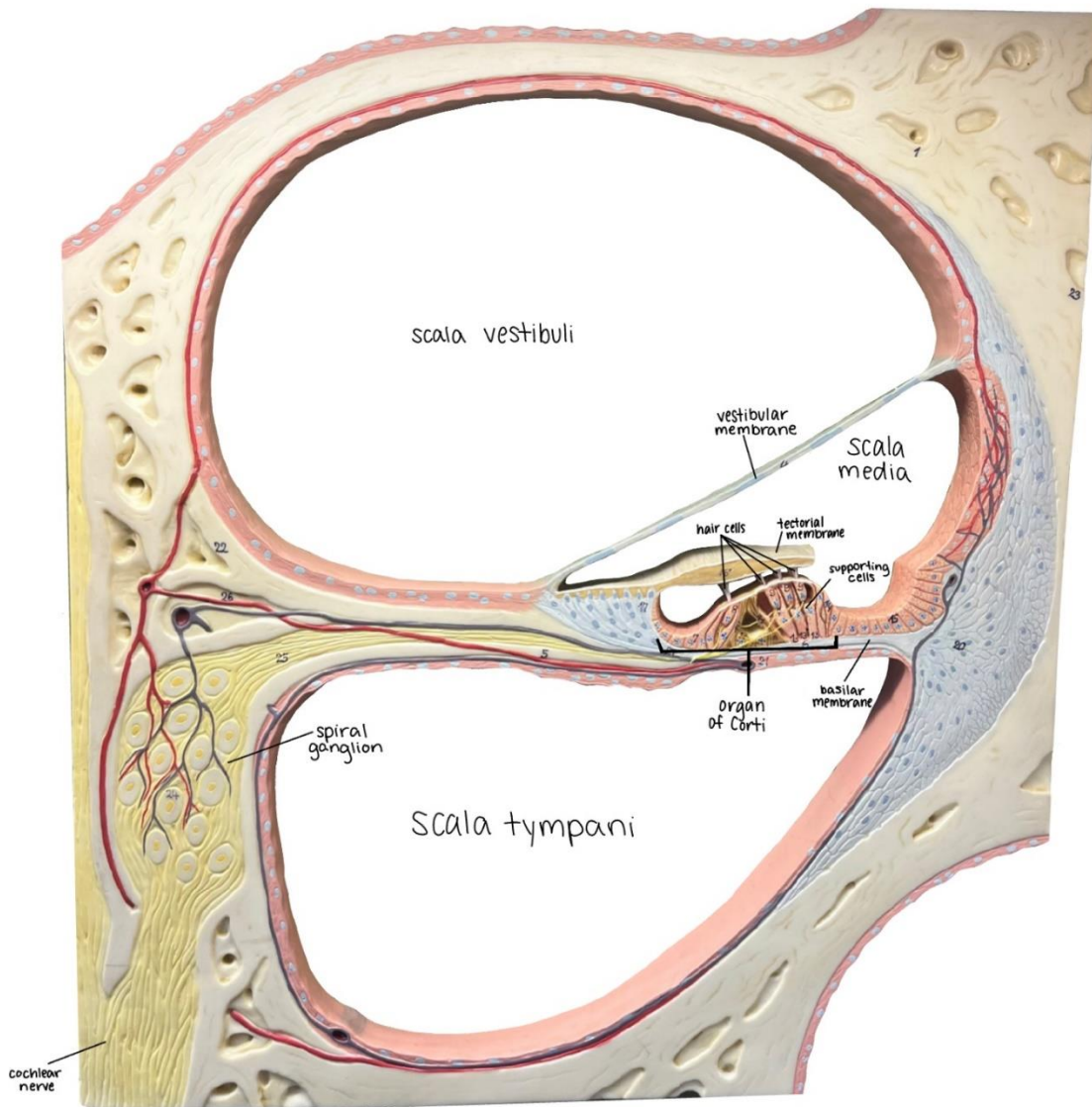

## 11. The Eyeball and Lacrimal Apparatus





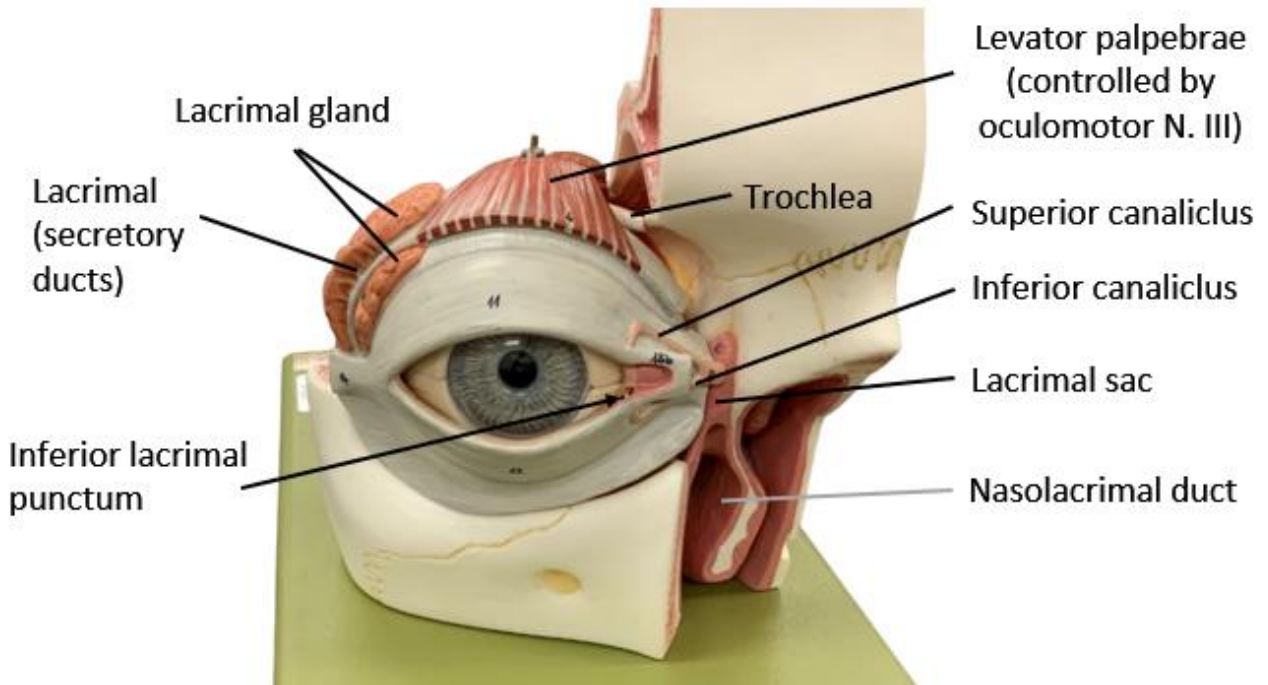

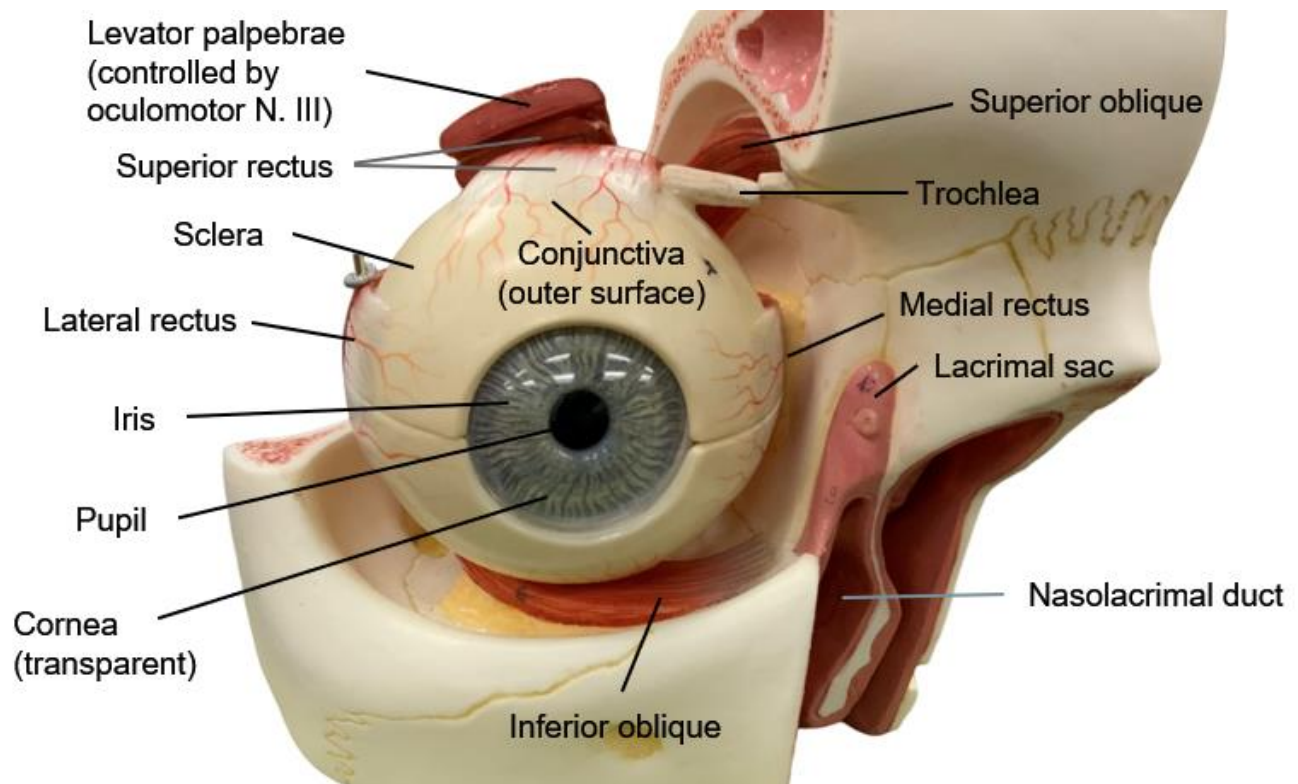

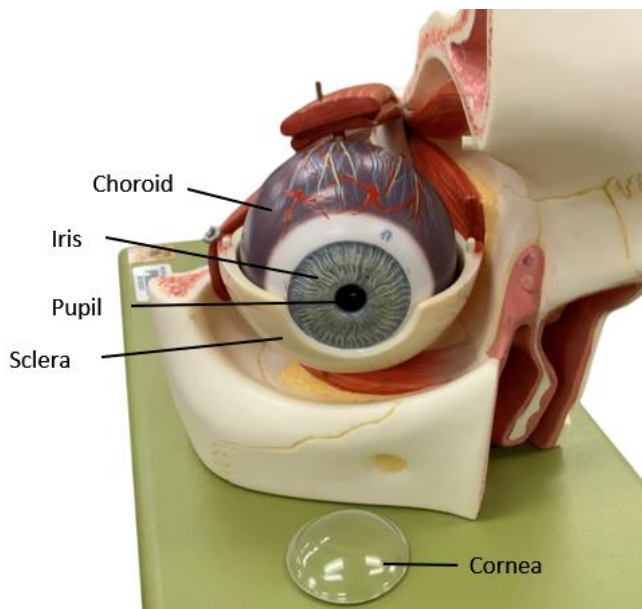

## 12. Midsagittal view of the Eye

